

Intramyocardial Angiogenic Cell Precursor Injection for Cardiomyopathy Kitipan V Arom, Permyos Ruengsakulrach and Vibul Jotisakulratana Asian Cardiovasc Thorac Ann 2008;16:143-148

This information is current as of June 4, 2008

The online version of this article, along with updated information and services, is located on the World Wide Web at: http://asianannals.ctsnetjournals.org/cgi/content/full/16/2/143

The Asian Cardiovascular & Thoracic Annals is the official journal of The Asian Society for Cardiovascular Surgery and affiliated journal of The Association of Thoracic and Cardiovascular Surgeons of Asia.

Intramyocardial Angiogenic Cell Precursor **Injection for Cardiomyopathy**

Kitipan V Arom, PhD, Permyos Ruengsakulrach, PhD, Vibul Jotisakulratana, MD

Cardiovascular Surgery Bangkok Heart Hospital Bangkok, Thailand

ABSTRACT

Stem cell therapy for heart failure is a rapidly progressing field. The objective of this study was to assess the safety, and short-term results of thoracoscopic direct injection of angiogenic cell precursors into patients with endstage cardiomyopathy. Cells were obtained from the patient's own blood, avoiding immunological concerns. The number of cells prior to injection was $29.1 \pm 18.9 \times 10^6$. Forty-one patients with cardiomyopathy (mean age, 58.5 ± 14.3 years) underwent stem cell injection; 21 had dilated cardiomyopathy and 20 had ischemic cardiomyopathy. Overall ejection fraction improved significantly by $4.8\% \pm 7.5\%$ at 149 ± 98 days postoperatively. It increased from $25.9\% \pm 8.6\%$ to $28.7\% \pm 9.8\%$ in dilated cardiomyopathy, and from $26.6\% \pm 5.8\%$ to $33.6\% \pm 7.8\%$ in ischemic cardiomyopathy. New York Heart Association functional class was significantly better at 2 months in both groups. It was concluded that thoracoscopic intramyocardial angiogenic cell precursor injection is feasible and safe in patients with cardiomyopathy. The early results are good, and phase II trials are in progress.

INTRODUCTION

Stem cell transplantation is an emerging therapeutic approach to various diseases, which has been investigated extensively. Heart failure due to cardiomyopathy is one of the diseases in which stem cells might play an important role in the future. The aim of transplantation is to replace damaged cells and establish new blood vessels to restore contractility and blood supply to the heart. This can be achieved by introducing progenitor cells capable of differentiating into cardiomyocytes or promoting neovascularization. Animal studies have been conducted widely, but clinical data are limited.^{1,2} Results depend on the type of cell used, e.g., skeletal myoblast, bone marrow stem cell, circulating progenitor cell. Whether these cells can transdifferentiate into cardiomyocytes is controversial, particularly in terms of generating contractile function.^{3,4} The results also depend on delivery methods: intravenous, intracoronary, or direct intramyocardial injection (either transendocardial or transepicardial). The advantages of direct intramyocardial cell injection are that it is simple and achieves maximal cell delivery; the drawbacks are its

(Asian Cardiovasc Thorac Ann 2008;16:143-8)

invasiveness compared to the transcatheter approach, and the potential for arrhythmia. Microinvasive technology has a potential benefit in minimizing the trauma that can occur with the conventional approach. The objective of this study was to assess the safety, efficacy and short-term results of direct thoracoscopic stem cell injection into the myocardium in both dilated cardiomyopathy (DCM) and ischemic cardiomyopathy (ICM) in severely ill patients with intractable heart failure.

PATIENTS AND METHODS

Between May 25, 2005 and May 22, 2006, 41 patients underwent intramyocardial autologous stem cell injection. The study was approved by the Ethics Committee and Institutional Review Board. Informed consent was obtained from all patients before the procedure. Screening was carried out for severe contagious infections (HIV and hepatitis). Negative results were required for inclusion in the study. Malignancy during the preceding 3 years was also a criterion for exclusion. The mean age was 58.5 ± 14.3 years (range, 27–82 years). Twenty-one

Kitipan V Arom, PhD Tel: 66 2 310 3323 Fax: 66 2 310 3088 Email: karom@bangkokheart.com Bangkok Heart Hospital, 2 Soi Soonvijai 7, New Petchburi Road, Bangkok 10320, Thailand.

143

For reprint information contact:

Variable	DCM $(n = 21)$	ICM $(n = 20)$ 62.35 ± 10.38	
Age (years)	54.86 ± 16.73		
Males	16 (76.2%)	19 (95.0%)	
Mean NYHA class	2.88 ± 0.83	3.00 ± 0.68	
Diabetes	6 (28.6%)	10 (50.0%)	
Hypertension	6 (28.6%)	15 (75.0%)	
Renal failure	3 (14.3%)	4 (20.0%)	
COPD	0	4 (20.0%)	
Pulmonary hypertension	4 (19.0%)	5 (25.0%)	
Cerebrovascular accident	1 (4.8%)	4 (20.0%)	
Mitral regurgitation			
Mild	3 (14.3%)	0	
Moderate	6 (28.6%)	3 (15.0%)	
Severe	3 (14.3%)	7 (35.0%)	
Preoperative LVEF	$24.97\% \pm 8.74\%$	$26.09\% \pm 6.70\%$	
$BNP(pg\cdot mL^{-1})$	$2,988.41 \pm 2,760.46$	$5,208.05 \pm 5,938.85$	
No. of ACPs $(\times 10^6)$	27.05 ± 20.74	31.33 ± 16.99	
Cell viability	94.68% ± 4.35%	94.44% ± 3.10%	

Tabla 1	Charactoristics	of Dilatad	Cardiomyopathy	(DCM) on	Icohomio	Condiamyonathy	(ICM) Crouns
		of Dilateu		(DUM) and	1 Ischenne		(ICM) Groups

ACPs = angiogenic cell precursors, BNP = B-type natriuretic peptide, COPD = chronic obstructive pulmonary disease, LVEF = left ventricular ejection fraction, NYHA = New York Heart Association.

patients had DCM and 20 had ICM. In the ICM group, 9 patients had a previous percutaneous coronary intervention, and 10 had previous coronary artery bypass grafting. All patients had a coronary angiogram within 6 months, confirming coronary artery status before the procedure. They all underwent a preoperative workup that included routine chest radiography, electrocardiography, 2-dimensional echocardiography without stress testing, cardiac magnetic resonance imaging (MRI) or sestamibi myocardial perfusion scan, if necessary. Patients were excluded from the MRI study if they had contraindications to MRI (metallic implants). They all undertook a quality-of-life test (SF-36), 6-min walk test, New York Heart Association (NYHA) functional class evaluation, routine laboratory tests required for general anesthesia and B-type natriuretic peptide. The left ventricular (LV) ejection fraction (EF), end-systolic and end-diastolic volumes were determined using echocardiography or multiplanar cardiac catheterization and MRI. In addition to endstage heart failure, all patients had 2 or 3 comorbidities. Their characteristics and comorbidities are listed in Table 1.

The adult stem cells used in this study were angiogenic cell precursors (ACPs) developed by VesCell technology (TheraVitae, Israel).⁵ Angiogenic cell precursors were obtained from the patient's own blood, avoiding immunological concerns. Peripheral blood (250 mL) was collected using the same technique as for general blood donation, and sent for cell expansion. Blood for culture of aerobic and anaerobic bacteria was collected at the

same time. Multipotent progenitor cells rich in CD45, CD31^{Bright}, CD34⁺CD45^{-/Dim} and CD34^{Bright} cells were isolated from peripheral blood. Cells at a concentration of $1.5-3.0 \times 10^{6} \cdot \text{mL}^{-1}$ were cultured with vascular endothelial growth factor (R&D Systems, Minneapolis, MN, USA) and 5 IU·mL⁻¹ heparin (Kamada, Beit-Kama, Israel). The process of cell expansion took 5 days. The resulting ACPs expressed CD34, CD133, KDR, Tie-2, CD144, von Willebrand factor, CD31^{Bright}, concomitant binding of ulex-lectin, and uptake of acetylated low-density lipoprotein, secreted interleukin-8, vascular endothelial growth factor, angiogenin and formed tube-like structures in vitro. The number and viability of cells were checked and passed the quality control before use.

In the DCM group, cells were injected into the entire LV area. In the ICM group, cells were injected into nonviable myocardium and hypokinetic areas determined by MRI or echocardiogram and sestamibi myocardial perfusion scan. Cardiac MRI was conducted using 3.0 Tesla MR Scanner (Achieva 3.0T systems with Philips Quasar Dual gradients, Philips Medical Systems, The Netherlands). An initial first-pass myocardial perfusion MRI examination was performed using 0.1 mmol gadolinium chelate contrast material per kilogram of body weight, followed by a second 0.1 mmol·kg⁻¹ dose of the agent. This protocol vielded a cumulative 0.2 mmol·kg⁻¹ dose of gadolinium chelate contrast material that was administered as part of the myocardial viability assessment. No imaging was conducted during the second contrast material injection. The time between injections was the time required for



Figure 1. Port positions for a thoracoscopic intramyocardial cell injection; the middle port is for the thoracoscopic camera and the other 2 ports are for the left- and right-hand instruments.

myocardial perfusion MRI $(1-2 \min)$. The dose of contrast agent was the same as that used in 1.5 T MRI. In fact, the dose of contrast agent should be reduced by approximately half (0.5 mmol·kg⁻¹, total accumulation = 0.1 mmol·kg^{-1}), but this protocol did not work with our equipment. The delayed contrast enhancement study was initiated 15–20 min after the 2nd injection of gadolinium chelate. Wall motion at rest was assessed visually and described as normal, hypokinetic, akinetic or dyskinetic. For analysis of perfusion, the uptake pattern of contrast medium by myocardial tissue was assessed. Distinct uptake of contrast medium during the capillary phase was described as normal perfusion. The absence of uptake or clearly diminished uptake was described as a perfusion defect. Delayed hyperenhancement was classified as absent or present. The transmural extent of delayed enhancement was classified as 1%-25%, 26%-50%, 51%-75% or 76%-100%. The total volume of infarcted (hyperenhancing) tissue was calculated as follows. For each slice, hyperenhancing regions were contoured manually, and the area of hyperenhancing tissue was calculated. The volume was calculated by adding the areas and multiplying the resulting value by the slice thickness. The total mass of infarcted tissue was calculated by multiplying the total volume by the myocardial density (1.05). The number of infarcted segments per patient was counted and reported as percentage of total LV mass.

Under general anesthesia with one-lung ventilation, the patient was placed in the right lateral decubitus position. A small incision was made in the left chest

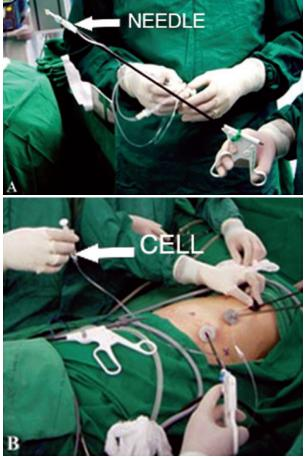

Figure 2. Needle and injection procedure; (A) Needle with the home-made guard at the end and extension line to the cell syringe; (B) The injection needle was guided and positioned by the grasper.

at the 5th intercostal space on the posterior axillary line. The thoracoscope, connected to a video camera, was placed through this incision. The chest cavity was examined, and the 2 other access ports were introduced at the 3rd and 7th intercostal spaces on the posterior axillary line (Figure 1). A thoracoscope with 30-degree and 0-degree lenses was used to allow the surgeon to open the pericardium longitudinally anterior and posterior to the phrenic nerve. This approach was accomplished with ease when the left pleural and pericardial cavity had never been invaded before. Time must be spent to free the pericardium from the heart without injury to the phrenic nerve. Damage to the phrenic nerve could be detrimental in this group of very seriously ill patients. The thoracoscopic instruments and appropriately placed pericardial traction stitches assisted in reaching all regions of the LV wall. Cell injection was carried out using a 23-guage butterfly needle with a home-made guard (Figure 2). The thickness of the LV wall, which varied according to the severity and extent of infarction and was predetermined by MRI, helped decide the depth of injection. The needle was

145

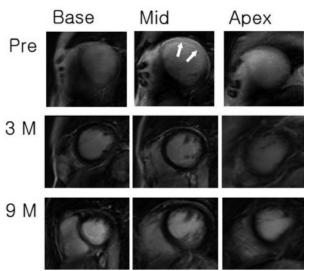

Figure 3. Cardiac magnetic resonance imaging with gadolinium contrast; top row: infarction seen as a bright signal (arrows) at the left ventricular anterior and lateral walls, extending from base to apex, before stem cell transplant. Left ventricular ejection fraction was 13.2% with end-diastolic volume of 296 mL; middle row: 3 months after stem cell transplant, there was no myocardial scar and ejection fraction was 20% with end-diastolic volume of 268 mL; bottom row: after 9 months, there was no myocardial scar and ejection fraction increased to 36.5% with end-diastolic volume of 175 mL.

brought to the heart and injections of 0.5 mL were performed manually using an extension line outside the chest. There were 30 sites in the whole LV free wall area (excluding the ventricular septum) in the DCM group, but only infarcted and hypokinetic areas in the ICM group were injected. Infarction in the interventricular septum area was also injected under transesophageal echocardiographic guidance using a long 25-guage needle through the LV free wall. After adequate hemostasis, the small openings were closed and a small chest drain was left in the opening at the 7th intercostal space. In case of reoperation, the left chest was opened by a minithoracotomy incision, 6-8 cm in length, at the 5th or 6th intercostal space for lysis adhesion, and cell injection was performed as for the thoracoscopic procedure. Both groups were followed up in the same manner with repeats of the preoperative measurements at 1, 3, 6 months and 1 year.

Continuous variables are given as mean \pm standard deviation. Categorical data are reported as proportions. The paired *t* test was used to compare mean preoperative LVEF and NYHA class with the postoperative results. A *p* value of less than 0.05 was considered significant. All statistical analyses were carried out with SPSS statistical package version 10.0 (SPSS Inc, Chicago, IL, USA).

RESULTS

Because of preexisting poor LV function and high comorbidity, all patients required inotropic support during intensive care unit stay. The plasma creatine kinase-MB level was 3.95 ± 1.21 ng·mL⁻¹, which may confirm the absence of significant cell damage during the injection. There were no major adverse cardiac events, such as neurological deficit, excessive postoperative bleeding, new renal insufficiency or pulmonary failure, and no malignant arrhythmias. All patients tolerated cardiac rehabilitation very well. The 6-min walk tests showed an improvement of nearly 126 meters in walking capacity (from 343.3 to 469.4 meters, n = 9, at 90 days). At a mean of 180 days after the injection, NYHA functional class improved from 2.69 ± 0.79 preoperatively to 1.63 ± 0.81 in the DCM group (n = 16, p < 0.05), and from 3.0 ± 0.52 to 1.94 ± 0.85 in the ICM group (n = 16, p < 0.05). The overall EF in both groups improved by 4.8 ± 7.5 percentage points (from $26.2\% \pm$ 7.2% to $31.1\% \pm 9.0\%$) at 149 ± 98 days postoperatively (n = 29, p < 0.05). Ejection fraction improved by 2.8 ± 9.1 percentage points (from $25.9\% \pm 8.6\%$ to $28.7\% \pm 9.8\%$) at 135 ± 88 days in the DCM group (n = 15, p = 0.3), and 7.1 ± 4.6 percentage points (from $26.6\% \pm 5.8\%$ to $33.6\% \pm 7.7\%$) at 164 ± 109 days in the ICM group (n = 14, p < 0.05). In the ICM group, the number of follow-up MRI scans was insufficient for analysis; however, there was a trend towards a decrease in percentage of infarction (Figure 3).

DISCUSSION

The newly discovered blood-borne progenitor cells have not undergone substantial trials in humans. This cell type has only just been separated and cultivated in amounts believed to be enough to repair damage in various organs, particularly the heart. Angiogenic cell precursors are characterized by features similar to endothelial progenitor cells with regard to bone marrow development, migration into the circulation and function. However, as ACPs induce blood vessel formation by a variety of means, and may differentiate into both blood vessel-forming cells and heart muscle cells. The term ACP is preferred over endothelial progenitor cell. Angiogenic cell precursors secrete tissue survival and regeneration factors and cytokines, which also facilitate the mobilization of additional progenitor cells and important elements involved in the healing process in the ischemic area. This potent combination of beneficial effects makes VesCell a powerful treatment for severe cardiac disorders.

Patients who failed to respond to medical and surgical treatment were included in this study. Most were in NYHA class II and III and waiting to become transplant candidates, so much sicker than those undergoing coronary artery bypass and valvular procedures. Almost half (DCM + ICM) had a moderate degree of mitral

and tricuspid regurgitation, pulmonary hypertension and multiple comorbidities. The improvements in NYHA functional class, 6-min walk test and LVEF are comparable to those of intracoronary or transendocardial autologous bone-marrow cell or intracoronary endothelial progenitor cell injection in both acute and chronic myocardial ischemia models. Left ventricular ejection fraction increased 6.7 percentage points after intracoronary injection of autologous bone-marrow cells and successful percutaneous coronary intervention for acute ST-segment elevation myocardial infarction in the BOOST trial.⁶ Schachinger and colleagues⁷ found no difference in the increase of LVEF (5-8 percentage points) with circulating progenitor cells (endothelial progenitor cells) or bone marrow-derived progenitor cells. Similar results were found in chronic myocardial ischemia: LVEF increased by 9.2% at 1 week and 10.5% at 3 months after intracoronary transplantation of autologous bone marrow-derived mononuclear cells.8 Left ventricular ejection fraction remained improved at 6 months and at 1 year after cell injection.9 Wang and colleagues10 reported no significant change in LV function or LV end-diastolic diameter after intracoronary injection of autologous mesenchymal stem cells in DCM; however, 6-min walk distance was significantly improved at 6 months, as in our study.

The proposed mechanisms of action of these cells are angiogenesis, transdifferentiation, cytokine release/paracrine action and homing signal.^{4,11–13} The actual mechanisms are not quite clear at this point. Surgical trauma itself has a potential effect of angiogenesis. The mechanism may be similar to that of transmyocardial laser revascularization, believed to be stimulation of neoangiogenesis via growth factors.¹⁴ It might also be the combination of growth factors enhancing the results of the treatment; however, experimental results are conflicting, and long-term clinical results of laser revascularization are unsatisfactory.¹⁵ In DCM, the mechanism of action is unclear.

The few complications in this study did not differ from the trans-catheter approach in which death, acute myocardial infarction or stent thrombosis were found after intracoronary autologous bone-marrow cell injection. The same complications after intracoronary endothelial progenitor cell injection were reported in the TOPCARE-AMI trial, at rates of 0%, 3.3% and 3.3%, respectively.¹⁶ During 18-month's follow-up in the BOOST randomized controlled trial, there was 3.3% recurrence of myocardial infarction and 17% of patients required target-vessel revascularization. There was no documented ventricular tachycardia or syncope in our study or in previously reported series. Echocardiography revealed no evidence of intramyocardial tumor formation or calcification, and no cancer was diagnosed during follow-up.¹⁷ Perin and colleagues¹⁸ reported trans-myocardial injection of bone marrow mononuclear cells via the NOGA Myostar catheter in chronic myocardial ischemia. There was 1 (7%) death at 14 weeks, presumed to be a sudden cardiac death, and no other major periprocedural complication such as sustained arrhythmias, nor did any significant arrhythmias occur while the patients were hospitalized.

This study was carried out to determine the feasibility of direct injection of progenitor cells into the myocardium. The safety of this procedure has never been documented, and our findings confirm that it is safe. We also investigated whether thoracoscopic and microinvasive intercostal approaches were feasible. Both endoscopic and microinvasive approaches allowed surgeons to reach all LV wall areas with minimal difficulty, even in redo cases, and the injection could be performed with ease. Further development would be to identify the type of cell with the greatest ease of harvesting and expansion. The dose-response relationship needs to be evaluated, and patient selection is also important. More basic science is required to explain the results and clarify patient selection. Large prospective randomized studies are needed to establish the role of stem cells in the treatment of heart failure.

The limitations of this study were due to its nature as a safety study, and thus the efficacy of intramyocardial angiogenic precursor cell injection was unclear. It was not randomized, and we did not have a control group with medical treatment alone. Left ventricular ejection fraction was followed up by either cardiac MRI or echocardiogram; therefore, there is bias in the evaluation of LV function. Follow-up was incomplete as the patients were mostly from overseas. Also, cardiologists were not blinded to the previous results of LV function tests. However, the NHYA class and quality-of-life score could be obtained directly from the patient.

It was concluded that thoracoscopic intramyocardial autologous ACP transplantation is feasible and safe in all cases of DCM and in both first-time and redo ICM patients. The early results are good; long-term results are pending. Many unanswered questions remain before expanding usage, such as what is the most effective type of stem cell, the underlying mechanism, optimal dosage, delivery route and long-term safety and efficacy? Randomized, double-blind, placebo-controlled trials are needed to confirm the benefit of this type of cell transplantation.

Presentation at the 9th Annual Scientific Meeting of the International Society for Minimally Invasive Cardiothoracic Surgery, San Francisco, June 7–10, 2006.

147

REFERENCES

- Balsam LB, Wagers AJ, Christensen JL, Kofidis T, Weissman IL, Robbins RC. Haematopoietic stem cells adopt mature haematopoietic fates in ischaemic myocardium. Nature 2004;428:668–73.
- Yeh ET, Zhang S, Wu HD, Korbling M, Willerson JT, Estrov Z. Transdifferentiation of human peripheral blood CD34+-enriched cell population into cardiomyocytes, endothelial cells, and smooth muscle cells in vivo. Circulation 2003;108:2070–3.
- Gruh I, Beilner J, Blomer U, Schmidd A, Schmidt-Richter I, Kruse ML, et al. No evidence of transdifferentiation of human endothelial progenitor cells into cardiomyocytes after coculture with neonatal rat cardiomyocytes. Circulation 2006;113:1326–34.
- Badorff C, Brandes RP, Popp R, Rupp S, Urbich C, Aicher A, et al. Transdifferentiation of blood-derived human adult endothelial progenitor cells into functionally active cardiomyocytes. Circulation 2003;107:1024–32.
- Porat Y, Porozov S, Belkin D, Shimoni D, Fisher Y, Belleli A, et al. Isolation of an adult blood-derived progenitor cell population capable of differentiation into angiogenic, myocardial and neural lineages. Br J Haematol 2006;135:703–14.
- Wollert KC, Meyer GP, Lotz J, Ringes-Lichtenberg S, Lippolt P, Breidenbach C, et al. Intracoronary autologous bone-marrow cell transfer after myocardial infarction: the BOOST randomised controlled clinical trial. Lancet 2004;364:141–8.
- Schachinger V, Erbs S, Elsasser A, Haberbosch W, Hambrecht R, Holschermann H, et al. Intracoronary bone marrowderived progenitor cells in acute myocardial infarction. N Engl J Med 2006;355:1210–21.
- Gao LR, Wang ZG, Zhu ZM, Fei YX, He S, Tian HT, et al. Effect of intracoronary transplantation of autologous bone marrow-derived mononuclear cells on outcomes of patients with refractory chronic heart failure secondary to ischemic cardiomyopathy. Am J Cardiol 2006;98:597–602.
- Beeres SL, Bax JJ, Dibbets-Schneider P, Stokkel MP, Fibbe WE, van der Wall EE, et al. Sustained effect of autologous bone marrow mononuclear cell injection in patients with refractory angina pectoris and chronic myocardial ischemia: twelve-month follow-up results. Am Heart J 2006;152:684.e11–6.

 Wang JA, Xie XJ, He H, Sun Y, Jiang J, Luo RH, et al. A prospective, randomized, controlled trial of autologous mesenchymal stem cells transplantation for dilated cardiomyopathy. Zhonghua Xin Xue Guan Bing Za Zhi 2006;34:107–10.

Arom

- Tse HF, Kwong YL, Chan JK, Lo G, Ho CL, Lau CP. Angiogenesis in ischaemic myocardium by intramyocardial autologous bone marrow mononuclear cell implantation. Lancet 2003;361:47–9.
- Kinnaird T, Stabile E, Burnett MS, Shou M, Lee CW, Barr S, et al. Local delivery of marrow-derived stromal cells augments collateral perfusion through paracrine mechanisms. Circulation 2004;109:1543–9.
- Bittira B, Shum-Tim D, Al-Khaldi A, Chiu RC. Mobilization and homing of bone marrow stromal cells in myocardial infarction. Eur J Cardiothorac Surg 2003;24:393–8.
- Horvath KA, Chiu E, Maun DC, Lomasney JW, Greene R, Pearce WH, et al. Up-regulation of vascular endothelial growth factor mRNA and angiogenesis after transmyocardial laser revascularization. Ann Thorac Surg 1999;68:825–9.
- Grauhan O, Krabatsch T, Lieback E, Hetzer R. Transmyocardial laser revascularization in ischemic cardiomyopathy. J Heart Lung Transplant 2001;20:687–91.
- Schachinger V, Assmus B, Britten MB, Honold J, Lehmann R, Teupe C, et al. Transplantation of progenitor cells and regeneration enhancement in acute myocardial infarction: final one-year results of the TOPCARE-AMI Trial. J Am Coll Cardiol 2004;44:1690–9.
- Meyer GP, Wollert KC, Lotz J, Steffens J, Lippolt P, Fichtner S, et al. Intracoronary bone marrow cell transfer after myocardial infarction: eighteen months' follow-up data from the randomized, controlled BOOST (BOne marrOw transfer to enhance ST-elevation infarct regeneration) trial. Circulation 2006;113:1287–94.
- Perin EC, Dohmann HF, Borojevic R, Silva SA, Sousa AL, Mesquita CT, et al. Transendocardial, autologous bone marrow cell transplantation for severe, chronic ischemic heart failure. Circulation 2003;107:2294–302.

Intramyocardial Angiogenic Cell Precursor Injection for Cardiomyopathy Kitipan V Arom, Permyos Ruengsakulrach and Vibul Jotisakulratana Asian Cardiovasc Thorac Ann 2008;16:143-148

Updated Information & Services	including high-resolution figures, can be found at: http://asianannals.ctsnetjournals.org/cgi/content/full/16/2/143
References	This article cites 18 articles, 4 of which you can access for free at: http://asianannals.ctsnetjournals.org/cgi/content/full/16/2/143#BIB L
Permissions & Licensing	Requests to reproduce this article in parts (figures, tables) or in its entirety should be submitted via email to: info@asiapex.com
Reprints	For ordering reprints, please email: info@asiapex.com

This information is current as of June 4, 2008

